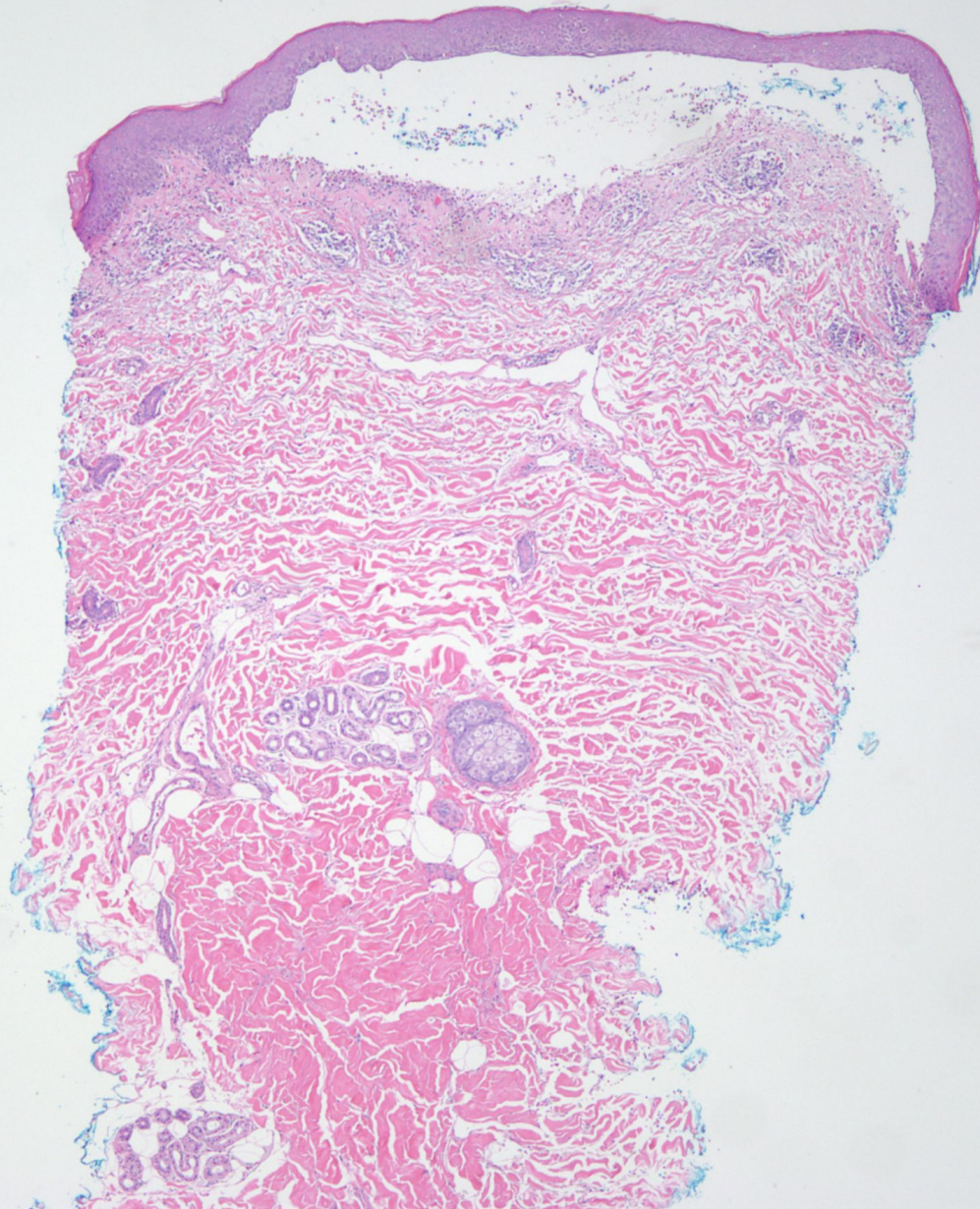
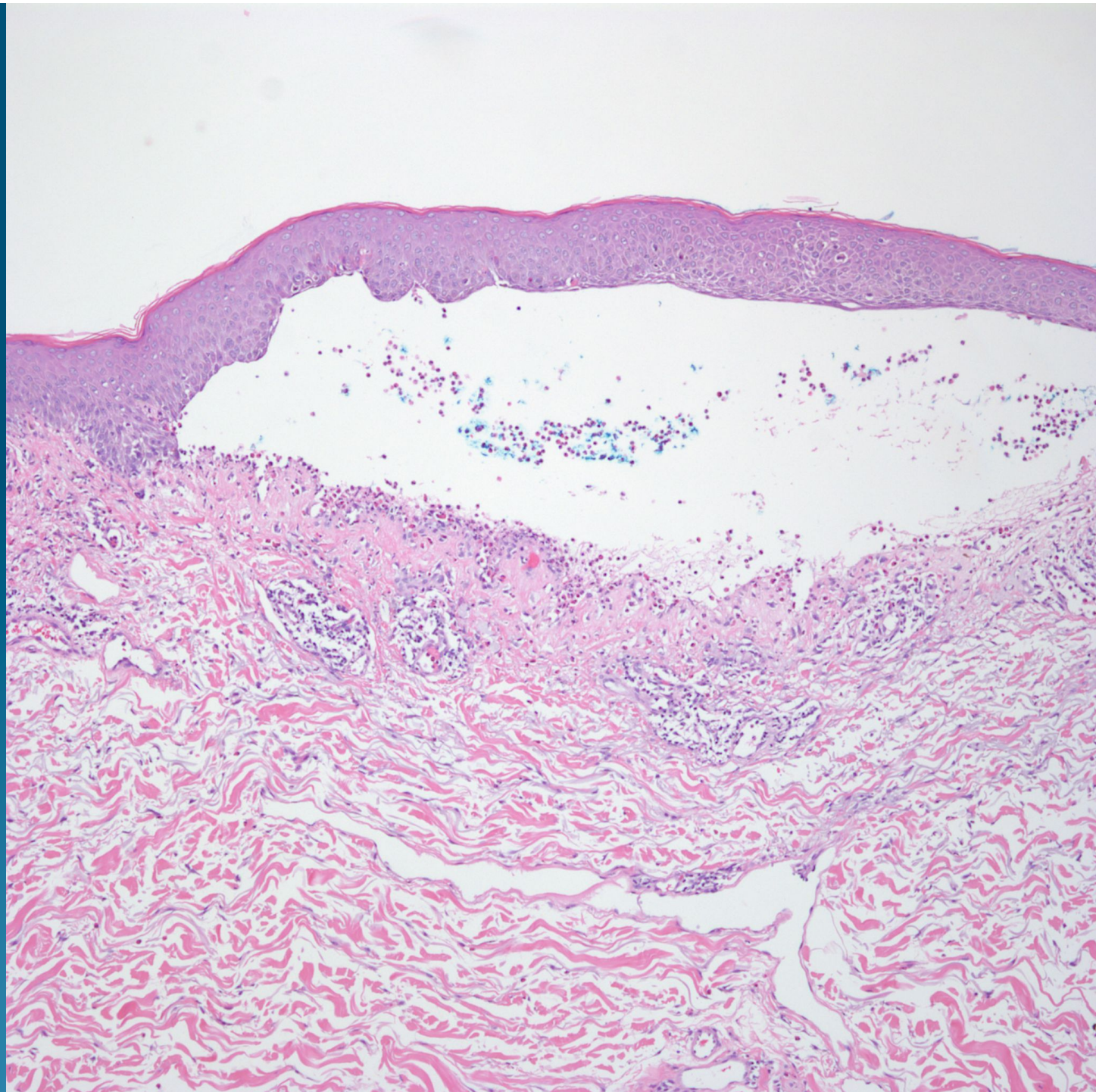
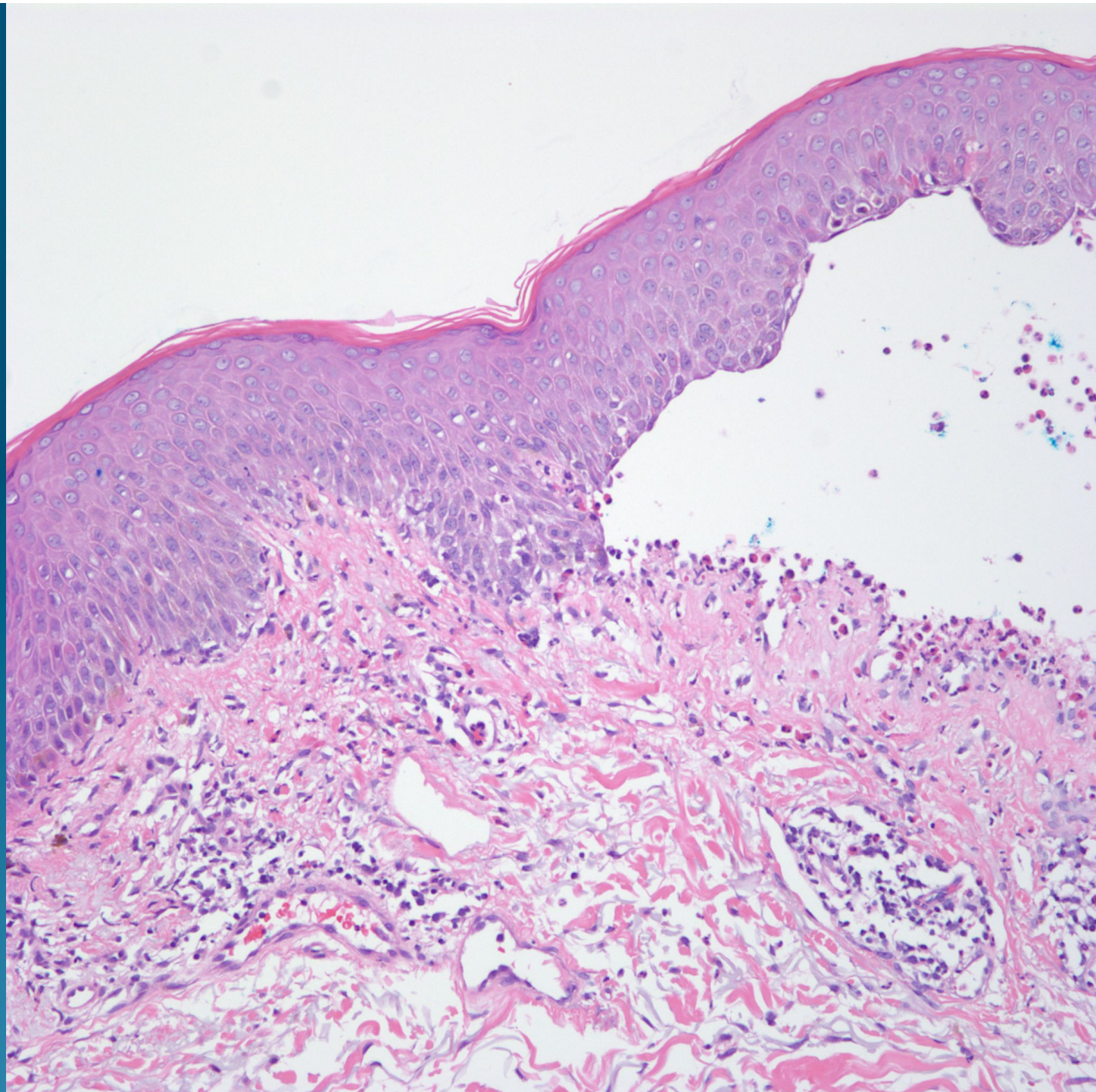
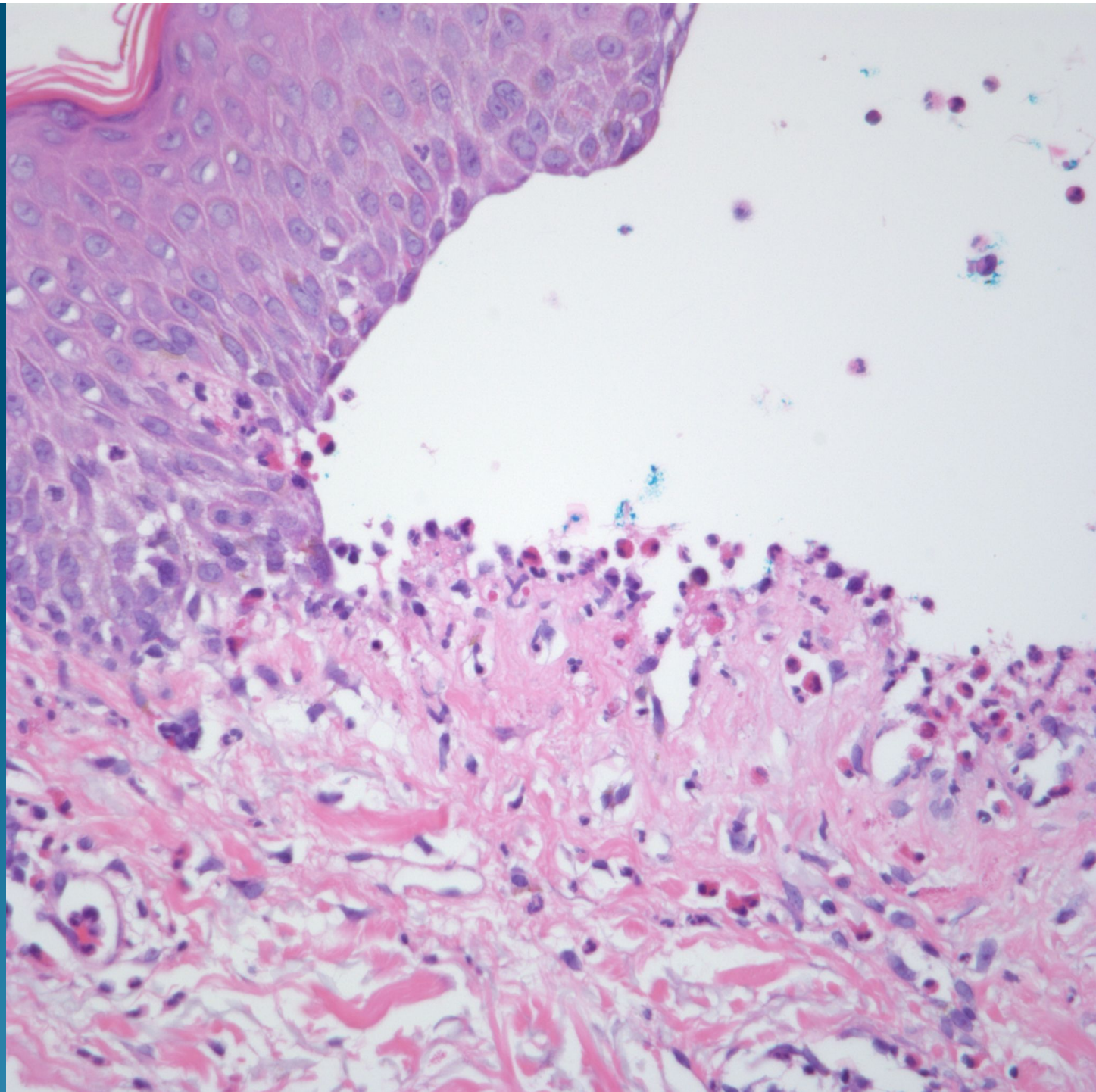








What is the best diagnosis?

- A. Bullous pemphigoid
- B. Pemphigus vulgaris
- C. Dermatitis herpetiformis
- D. Bullous Lupus Erythematosus
- E. Bullous mastocytosis

Bullous pemphigoid

Subepidermal bulla with numerous eosinophils



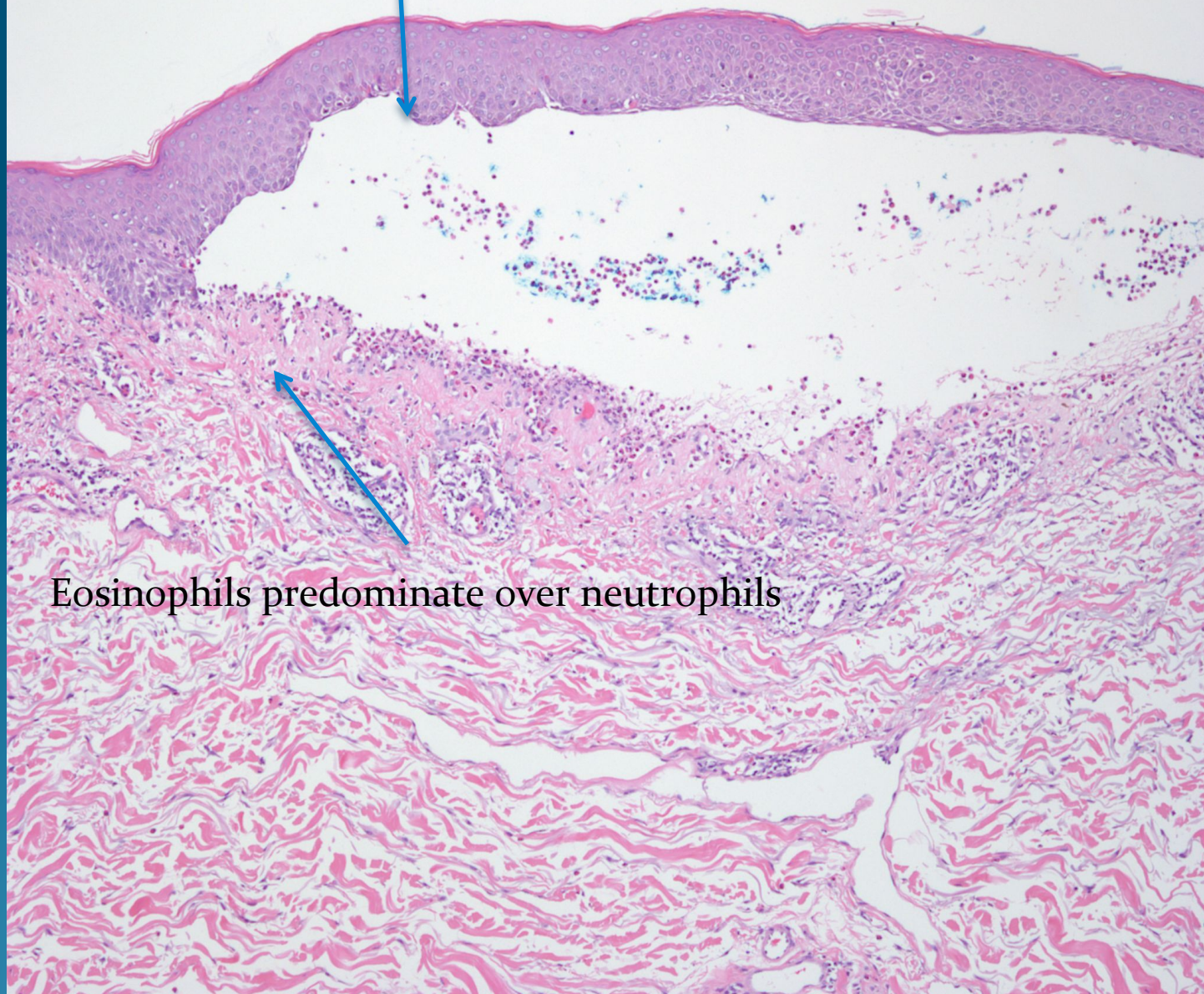

Eosinophils predominate over neutrophils